



Visual and keratometric outcomes following corneal collagen cross-linking in keratoconus: an experience from Nepal

Nisha Kumari Barnwal¹, Sanjay Kumar Sah^{1,2}, Bibek Chaudhary¹, Pankaj Ray Adhikari^{1,2} and Rajiv Ranjan Karn³

¹ Biratnagar Eye Hospital, Biratnagar, Nepal

² National Academy of Medical Science (NAMS), Kathmandu, Nepal

³ Lahan Eye and Ear Care System, Biratnagar, Nepal

ABSTRACT

Background: Keratoconus is a progressive corneal ectasia causing visual impairment, often initially managed using spectacles or rigid gas permeable contact lenses, which do not halt disease progression. Corneal collagen cross-linking (CXL) is the only treatment proven to stabilize the condition. Although its efficacy is well documented globally, data from Nepal are limited. This study evaluated visual and keratometric parameters before and after CXL in a cohort of Nepali patients with varying severities of keratoconus.

Methods: This retrospective, hospital-based study analyzed visual acuity and keratometric outcomes in patients with keratoconus who underwent epithelium-off CXL at Biratnagar Eye Hospital, Biratnagar, Nepal, between January 2019 and March 2023. Secondary data were extracted from medical records. Patients were classified into Amsler-Krumeich stages I–IV. Pre- and 1-month post-CXL assessments included uncorrected and best-corrected distance visual acuity (UCDVA and BCDVA, respectively) both recorded in logarithm of the minimum angle of resolution, keratometry, slit-lamp biomicroscopy, corneal topography, and fundus evaluation.

Results: A total of 195 eyes from 106 patients with keratoconus were analyzed; 84.0% (n = 89) underwent bilateral CXL. The mean (standard deviation [SD]) age was 19.4 (4.9) years, with most (n = 43, 40.6%) aged 16–20 years. Male patients comprised 71.7% (n = 76) of the cohort. Following CXL, overall BCDVA improved, with statistically significant gains in stages I and IV (both $P < 0.05$). UCDVA significantly improved in stage II ($P < 0.05$). In stage I and II eyes, the average keratometry became flatter by -0.4 D and -0.2 D, respectively (both $P < 0.05$). The mean average keratometry remained comparable to baseline in stage III and IV eyes (both $P > 0.05$).

Conclusions: This study provides important region-specific evidence that CXL was associated with favorable visual and keratometric outcomes in this cohort of Nepali patients, particularly in early stages. Significant improvements in BCDVA, as well as keratometric flattening, were observed in stage I and IV and in stage I and II eyes, respectively. Although advanced-stage eyes (III and IV) showed keratometric stability without significant flattening, the results suggest that CXL can slow or halt disease progression even in later stages. These findings highlight the importance of early diagnosis and timely intervention. Further prospective, multicenter studies are warranted to optimize treatment protocols and expand the understanding of CXL outcomes in this patient population.

KEYWORDS

keratoconus, corneal collagen cross-linking, ultraviolet therapies, ultraviolet A, vitamin B2, corneal topographies, visual acuities

Correspondences: Sanjay Kumar Sah, Biratnagar Eye Hospital, Biratnagar, Nepal and National Academy of Medical Sciences (NAMS), Kathmandu, Nepal. Emails: sanjay.sah@erec-p.org, eye.sahsanjay@gmail.com. ORCID iD: <https://orcid.org/0000-0003-1223-0017>

How to cite this article: Barnwal NK, Sah SK, Chaudhary B, Adhikari PR, Karn RR. Visual and keratometric outcomes following corneal collagen cross-linking in keratoconus: an experience from Nepal. Med Hypothesis Discov Innov Optom. 2025 Spring; 6(1): 15-21. DOI: <https://doi.org/10.51329/mehdiptometry217>

Received: 11 March 2025; Accepted: 29 April 2025



Copyright © Author(s). This is an open-access article distributed under the terms of the Creative Commons Attribution-NonCommercial 4.0 International License (<https://creativecommons.org/licenses/by-nc/4.0/>) which permits copy and redistribute the material just in noncommercial usages, provided the original work is properly cited.



INTRODUCTION

Keratoconus is a progressive, non-inflammatory, ectatic disorder of the cornea featuring localized stromal thinning and conical protrusion, leading to irregular astigmatism and progressive visual impairment [1-3]. The condition typically presents during the second decade of life [1, 4] and progresses variably depending on individual risk factors and environmental influences [3, 4].

Globally, the reported prevalence of keratoconus is approximately 50–230 per 100 000 individuals, although newer diagnostic modalities suggest higher rates, with incidence estimates ranging from 2530–3333 per 100 000 in certain populations [5-9]. Prevalence also varies significantly across geographical regions and ethnic groups, with higher rates reported in South Asian, Middle Eastern, and Black populations [6-8].

Initial management of keratoconus often involves spectacles to correct refractive error; however, as the disease progresses and irregular astigmatism increases, rigid gas permeable (RGP) contact lenses are frequently required to achieve acceptable visual acuity [3, 10, 11]. Although RGP lenses improve vision by masking corneal irregularities, they do not alter the underlying biomechanical instability or halt disease progression [10, 11].

In recent years, corneal collagen cross-linking (CXL) has emerged as the only evidence-based intervention shown to slow or halt the progression of keratoconus [12, 13]. This minimally invasive procedure involves the application of riboflavin (vitamin B2) eye drops to the corneal stroma followed by controlled exposure to ultraviolet-A (UVA) light. The resulting photochemical reaction strengthens the corneal collagen matrix by forming additional covalent bonds between collagen fibers, thereby enhancing corneal biomechanical rigidity and stability [14].

Numerous international studies have demonstrated the efficacy of CXL in stabilizing keratoconus, with improvements in visual acuity and corneal topographic parameters [15, 16]. However, there remains a paucity of region-specific data, particularly from low- and middle-income countries such as Nepal [17], where ethnic, environmental, and healthcare system variables may influence disease presentation and treatment outcomes.

Therefore, we evaluated the efficacy of CXL in Nepali patients with varying severities of keratoconus by comparing pre- and post-treatment visual acuity and keratometric parameters at a tertiary eye care center.

METHODS

This hospital-based retrospective study evaluated pre- and post-CXL visual acuity and keratometric parameters in patients with keratoconus who underwent CXL between January 2019 and March 2023 at Biratnagar Eye Hospital, Biratnagar, Nepal. Ethical approval was obtained from the Institutional Review Committee of Biratnagar Eye Hospital (BEH-IRC-81/A). The study adhered to the principles outlined in the Declaration of Helsinki. Written informed consent was obtained from all participants prior to inclusion, and strict confidentiality was maintained throughout the study. No physical or psychological harm was inflicted on any participant.

This study employed a quantitative approach using secondary data extracted from hospital records maintained by the Contact Lens and Cornea Department of Biratnagar Eye Hospital. A non-probability convenience sampling method was used to identify eligible cases [18]. Patients were included if they had been diagnosed with keratoconus, had undergone CXL, had complete pre- (Figure 1) and post-treatment (Figure 2) data available in the hospital records, and were attending follow-up visits for contact lens evaluation after CXL. Patients who had undergone any ocular surgery other than CXL or had coexisting corneal pathologies (e.g., herpes simplex keratitis) were excluded.

Medical records of patients meeting the inclusion criteria were reviewed, and demographic information, laterality of the eye that underwent CXL, visual acuities, and average keratometry readings before and after CXL were recorded for each treated eye. Patients were stratified into five age groups: 10–15 years, 16–20 years, 21–25 years, 26–30 years, and over 30 years, with the number of patients in each group recorded. Visual acuity assessments included uncorrected distance visual acuity (UCDVA) and best-corrected distance visual acuity (BCDVA), both recorded in logarithm of the minimum angle of resolution (logMAR) notation. Manifest refraction was performed using objective retinoscopy (Heine Beta-200 Streak Retinoscope; Heine Optotechnik, Herrsching, Germany) and refined subjectively. A detailed anterior segment evaluation was conducted using a slit-lamp biomicroscope (SL 800; Carl Zeiss Meditec, Dublin, CA, USA). A detailed fundus examination was performed under the slit lamp with a 90 diopter (D) non-contact lens (Volk Optical, Inc., Mentor, OH, USA). Corneal topography was performed using the Sirius Scheimpflug camera–Placido disc topography system (CSO Costruzione Strumenti Oftalmici Srl, Scandicci, Florence, Italy).

All eyes underwent epithelium-off CXL using a standard protocol, performed by a single experienced specialist to ensure procedural consistency [19-22]. A single postoperative medication regimen was administered to all patients, following established protocols [19-22].

Keratoconus severity was classified using the Amsler–Krumeich classification system, which stratifies the disease into four clinical stages (I–IV) based on topographic, refractive, pachymetric, and slit-lamp findings [23]. This classification was applied to categorize eyes prior to CXL and to evaluate treatment outcomes according to disease severity.

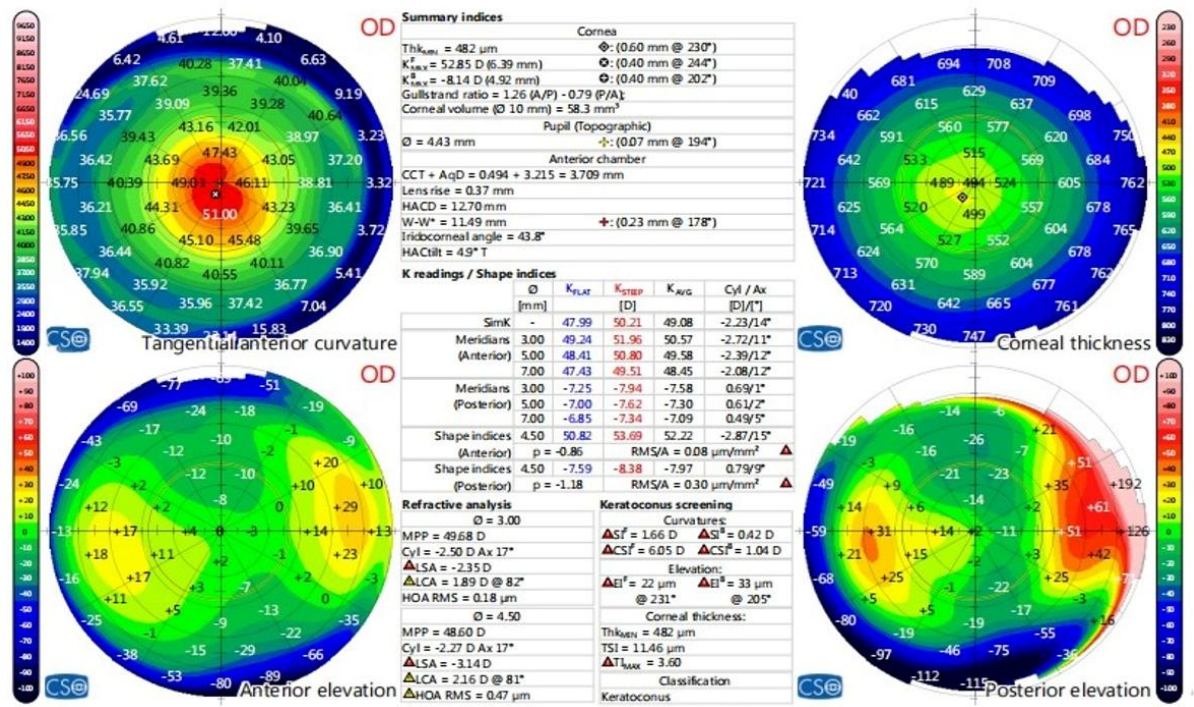

Figure 1. Pre-corneal collagen cross-linking (CXL) corneal topography of a representative eye with keratoconus captured using the Sirius Scheimpflug camera–Placido disc topography system (CSO, Florence, Italy). Elevation and pachymetry maps confirm corneal ectasia with minimum corneal thickness exceeding 400 μm .

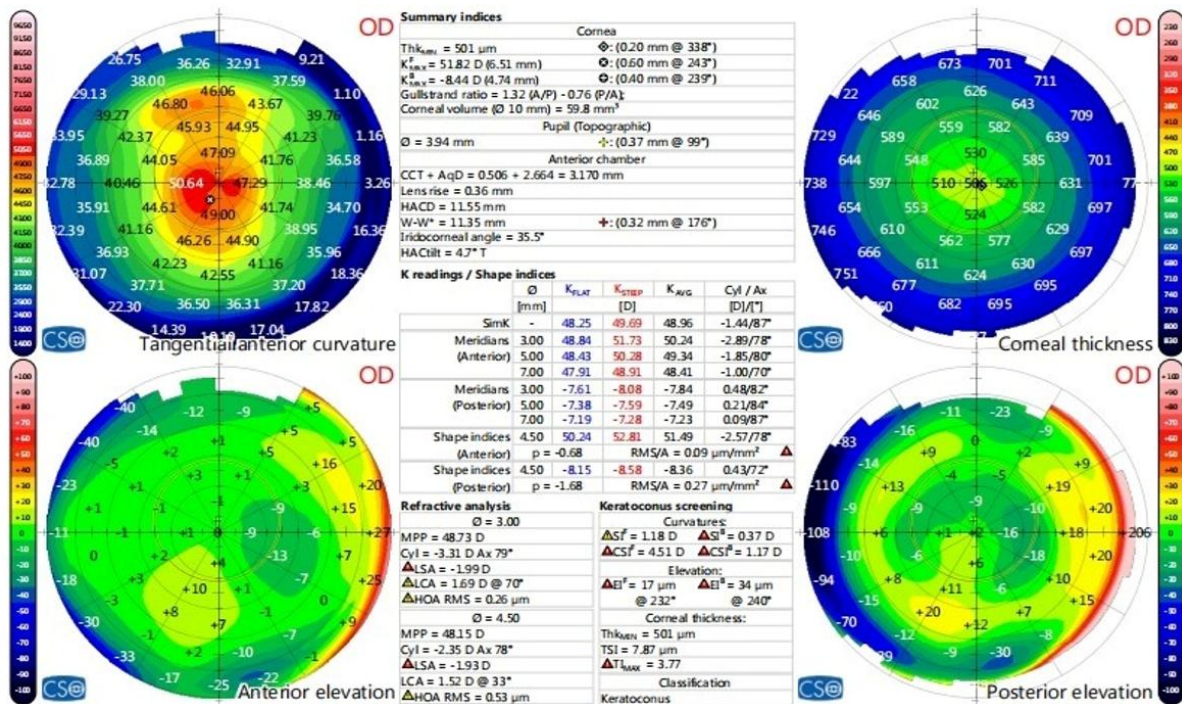

Figure 2. Post-corneal collagen cross-linking (CXL) corneal topography of the same eye at 1-month follow-up, imaged using the Sirius Scheimpflug camera–Placido disc topography system (CSO, Florence, Italy). The topographic map reveals mild central corneal flattening and stabilization of keratometric readings. No obvious increase in corneal steepening is evident on this postoperative topography, suggesting early postoperative biomechanical stabilization following epithelium-off CXL [19–22].

Relevant data were extracted from eligible patient records and entered into a Microsoft Excel spreadsheet (Microsoft Corp., Redmond, WA, USA) for analysis. To ensure patient confidentiality, identifying information was recorded on a separate master sheet accessible only to the principal investigator. Each eye that had undergone CXL was individually coded and analyzed. Statistical analyses were performed using IBM SPSS Statistics software, version 20.0 (IBM Corp., Armonk, NY, USA). The Shapiro–Wilk test was used to assess the normality of continuous data distributions. Descriptive statistics are used to summarize the dataset: categorical variables are expressed as frequencies and percentages, whereas continuous variables are reported as means and standard deviations (SDs). Pre- and post-CXL values for UCDVA, BCDVA, and average keratometry were compared using paired t-tests. For all continuous variables, the change was calculated as the baseline value minus the postoperative value (pre – postoperative); therefore, negative values indicate an increase after CXL, whereas positive values indicate a decrease after CXL. A *P*-value of < 0.05 was considered statistically significant.

RESULTS

A total of 195 eyes with keratoconus were included in the study, comprising 96 right eyes and 99 left eyes. Among the 106 patients, 89 (84.0%) underwent bilateral CXL, whereas 17 (16.0%) received unilateral treatment. Most patients (*n* = 43, 40.6%) were in the 16–20-year age group (Table 1). The overall mean (SD) age was 19.4 (4.9) years, with ages ranging from 11 to 36 years. The mean patient ages according to keratoconus stage are summarized in Table 2. Most participants were male (*n* = 76; 71.7%). Sex distribution according to keratoconus stage is detailed in Table 2.

Table 1. Distribution of patients by age group

Age Group	n (%)
10 to 15 y	26 (24.5)
16 to 20 y	43 (40.6)
21 to 25 y	26 (24.5)
26 to 30 y	8 (7.6)
> 30 y	3 (2.8)

Abbreviation: y, years; n, numbers of patients; %, percentage.

Table 2. Demographic characteristics of participants by stage of keratoconus and in all

Stage	Eyes, n (%)	Male / Female, n (%)	Age (y), Mean ± SD
Stage I	108 (55.5)	41 (38.7) / 17 (16.0)	20.3 ± 5.3
Stage II	66 (33.8)	25 (23.6) / 10 (9.4)	18.6 ± 4.4
Stage III	10 (5.1)	6 (5.7) / 1 (0.9)	16.1 ± 3.0
Stage IV	11 (5.6)	4 (3.8) / 2 (1.9)	17.6 ± 2.4
Total	195 (100.0)	76 (71.7) / 30 (28.3)	19.4 ± 4.9

Abbreviation: n, numbers; %, percentage; y, years; SD, standard deviation. Note: Keratoconus severity was classified using the Amsler–Krumeich classification system, which stratifies the disease into four clinical stages (I–IV) based on topographic, refractive, pachymetric, and slit-lamp findings [23].

Table 3. Changes in variables of the patients with varying severities of keratoconus who underwent CXL

Stage	Variables	Pre-CXL	1 month Post-CXL	Change	<i>P</i> -value
Stage-I	UCDVA (logMAR), Mean ± SD	0.6 ± 0.4	0.6 ± 0.4	+ 0.1 ± 0.2	0.078
	BCDVA (logMAR), Mean ± SD	0.1 ± 0.1	0.1 ± 0.9	+ 0.02 ± 0.1	0.002
	Average K (D), Mean ± SD	46.0 ± 1.5	46.4 ± 2.0	- 0.4 ± 1.4	0.024
Stage -II	UCDVA (logMAR), Mean ± SD	0.9 ± 0.4	0.9 ± 0.4	+ 0.1 ± 0.3	0.012
	BCDVA (logMAR), Mean ± SD	0.1 ± 0.1	0.1 ± 0.1	+ 0.02 ± 0.1	0.055
	Average K (D), Mean ± SD	50.1 ± 1.3	50.2 ± 1.4	- 0.2 ± 0.6	0.004
Stage -III	UCDVA (logMAR), Mean ± SD	1.1 ± 0.4	1.0 ± 0.4	+ 0.1 ± 0.3	0.103
	BCDVA (logMAR), Mean ± SD	0.1 ± 0.1	0.1 ± 0.1	+ 0.02 ± 0.1	0.148
	Average K (D), Mean ± SD	53.8 ± 0.6	53.9 ± 0.9	- 0.1 ± 0.8	0.425
Stage-IV	UCDVA (logMAR), Mean ± SD	1.2 ± 0.4	1.2 ± 0.4	- 0.01 ± 0.2	0.583
	BCDVA (logMAR), Mean ± SD	0.3 ± 0.2	0.2 ± 0.2	+ 0.1 ± 0.1	0.007
	Average K (D), Mean ± SD	58.8 ± 3.2	58.1 ± 3.4	+ 0.8 ± 2.5	0.098

Abbreviation: CXL, corneal collagen cross-linking; UCDVA, uncorrected distance visual acuity; logMAR, logarithm of the minimum angle of resolution; SD, standard deviation; BCDVA, best-corrected distance visual acuity; K, keratometry; D, diopters. Note: *P*-values < 0.05 are shown in bold; Change was calculated as pre – postoperative value. Negative values indicate an increase after CXL, whereas positive values indicate a decrease after CXL; Keratoconus severity was classified using the Amsler–Krumeich classification system, which stratifies the disease into four clinical stages (I–IV) based on topographic, refractive, pachymetric, and slit-lamp findings [23].

Table 3 summarizes the mean values and changes in visual acuity and average keratometry across different stages of keratoconus in the 195 treated eyes. Statistically significant improvement in BCDVA with contact lenses was observed in stage I and stage IV eyes (both $P < 0.05$) at 1 month post-CXL, whereas BCDVA remained stable in stages II and III (both $P > 0.05$). UCDVA improved significantly in stage II eyes ($P < 0.05$) and remained stable in stages I, III, and IV (all $P > 0.05$) (**Table 3**). Significant reductions in average keratometry were noted in stage I and II eyes (both $P < 0.05$) at 1 month post-CXL, with mean flattenings of -0.4 D and -0.2 D, respectively (**Table 3**). In contrast, mean keratometry values in stage III and IV eyes remained comparable to those at baseline (both $P > 0.05$), suggesting disease stabilization (**Table 3**). These findings suggest that CXL may be most effective in inducing topographic and visual improvement in early-stage keratoconus and may help arrest progression in more advanced stages.

DISCUSSION

This study evaluated the visual and keratometric outcomes of CXL in a cohort of Nepali patients with keratoconus across all clinical stages. Our findings suggest that CXL may be most effective in early-stage disease, with significant improvements in vision and keratometric flattening in early stages. In contrast, stage III and IV eyes exhibited keratometric stability without significant regression, suggesting that, although CXL may not reverse advanced disease, it can still halt progression. These results highlight the importance of early diagnosis and timely intervention in preserving visual function.

CXL is a promising intervention for biomechanically stabilizing the corneal stroma and preventing ectatic progression [24-27]. In our cohort of 195 eyes, most were in early stages (stage I: 108 eyes; stage II: 66 eyes), with a marked male predominance ($n = 76$, 71.7%), consistent with findings in prior studies [28, 29]. Preoperative and follow-up assessments included UCDVA, BCDVA, and topographic analysis. Statistically significant improvement in BCDVA was observed in stage I and IV eyes, whereas UCDVA improved significantly in stage II. Keratometric flattening was evident in stage I and II eyes (-0.4 D and -0.2 D, respectively), whereas advanced stages remained stable. These outcomes align with previous reports demonstrating the efficacy of CXL in improving or stabilizing visual and topographic parameters in keratoconus [30-32].

Our findings corroborate the conclusions of a Cochrane systematic review [33], which reported that CXL may reduce the risk of keratoconus progression, particularly in early disease, although the evidence quality was low because of variability in trial designs and outcomes. Compared to the randomized controlled trials reviewed [33], our study included a wider patient age range, applied a standardized epithelium-off CXL protocol, and provides real-world evidence supporting the early use of CXL, particularly in regions with a high disease burden.

A key strength of this study lies in its relatively large sample size and inclusion of all stages of keratoconus, enabling a stage-specific analysis of outcomes. Standardized treatment protocols and consistent postoperative follow-up enhanced the internal validity of the results. However, the retrospective design and single-center setting limit the generalizability of our findings. The lack of long-term follow-up precludes inferences of sustained efficacy beyond 1 year. Additionally, detailed sociodemographic data and allergy history were not documented, which may have influenced disease presentation and progression. Selection bias and incomplete records are also potential limitations. Further multicenter, prospective studies with extended follow-up and incorporation of corneal biomechanical parameters are warranted to validate these findings and support the development of region-specific clinical guidelines.

CONCLUSIONS

This study provides important region-specific evidence that CXL was associated with favorable visual and keratometric outcomes in this cohort of Nepali patients with keratoconus, particularly in the early stages. Among 195 treated eyes, significant improvements in visual acuity and keratometric stability were observed, particularly in early-stage disease. Average keratometry readings flattened significantly in stage I and II eyes, reflecting a measurable biomechanical response to CXL in the earlier stages of keratoconus. Stage III and IV eyes maintained topographic stability without significant flattening, indicating that, although structural progression may be slowed, reversal of corneal steepening is less likely in advanced disease. These findings reinforce the value of timely intervention with CXL to preserve visual function and stabilize corneal architecture in keratoconus. Considering the younger age distribution and male predominance in our cohort, early screening and timely referral remain critical in these high-risk populations. Further prospective studies with longer follow-up periods and broader geographic Nepalese representation are warranted to expand on these findings, guide national protocols for keratoconus management, and optimize outcomes for patients with keratoconus in Nepal.

ETHICAL DECLARATIONS

Ethical approval: Ethical approval was obtained from the Institutional Review Committee of Biratnagar Eye Hospital (BEH-IRC-81/A). The study adhered to the principles outlined in the Declaration of Helsinki. Written informed consent was obtained from all participants prior to inclusion, and strict confidentiality was maintained throughout the study. No physical or psychological harm was inflicted on any participant.

Conflict of interests: None.

FUNDING

None.

ACKNOWLEDGMENTS

The authors thank the entire team of Biratnagar Eye Hospital for their support during data collection and clinical evaluations.

REFERENCES

1. Ertan A, Muftuoglu O. Keratoconus clinical findings according to different age and gender groups. *Cornea*. 2008 Dec;27(10):1109-13. doi: [10.1097/ICO.0b013e31817f815a](https://doi.org/10.1097/ICO.0b013e31817f815a). PMID: [19034122](https://pubmed.ncbi.nlm.nih.gov/19034122/).
2. Badawi AE. Accelerated corneal collagen cross-linking in pediatric keratoconus: One year study. *Saudi J Ophthalmol*. 2017 Jan-Mar;31(1):11-18. doi: [10.1016/j.sjopt.2017.01.002](https://doi.org/10.1016/j.sjopt.2017.01.002). Epub 2017 Jan 25. PMID: [28337057](https://pubmed.ncbi.nlm.nih.gov/28337057/); PMCID: [PMC5352941](https://pubmed.ncbi.nlm.nih.gov/PMC5352941/).
3. Alqudah N. Keratoconus: imaging modalities and management. *Med Hypothesis Discov Innov Ophthalmol*. 2024 Jul 1;13(1):44-54. doi: [10.51329/mehdiophthal1493](https://doi.org/10.51329/mehdiophthal1493). PMID: [38978828](https://pubmed.ncbi.nlm.nih.gov/38978828/); PMCID: [PMC11227666](https://pubmed.ncbi.nlm.nih.gov/PMC11227666/).
4. Kankariya VP, Kymionis GD, Diakonis VF, Yoo SH. Management of pediatric keratoconus - evolving role of corneal collagen cross-linking: an update. *Indian J Ophthalmol*. 2013 Aug;61(8):435-40. doi: [10.4103/0301-4738.116070](https://doi.org/10.4103/0301-4738.116070). PMID: [23925333](https://pubmed.ncbi.nlm.nih.gov/23925333/); PMCID: [PMC3775083](https://pubmed.ncbi.nlm.nih.gov/PMC3775083/).
5. Asimellis G, Kaufman EJ. Keratoconus. 2024 Apr 12. In: StatPearls [Internet]. Treasure Island (FL): StatPearls Publishing; 2025 Jan-. PMID: [29262160](https://pubmed.ncbi.nlm.nih.gov/29262160/).
6. Singh RB, Parmar UPS, Jhanji V. Prevalence and Economic Burden of Keratoconus in the United States. *Am J Ophthalmol*. 2024 Mar;259:71-78. doi: [10.1016/j.ajo.2023.11.009](https://doi.org/10.1016/j.ajo.2023.11.009). Epub 2023 Nov 10. PMID: [37951332](https://pubmed.ncbi.nlm.nih.gov/37951332/).
7. Hashemi H, Khabazkhoob M, Yazdani N, Ostadimoghaddam H, Norouzirad R, Amanzadeh K, Mirafteb M, Derakhshan A, Yekta A. The prevalence of keratoconus in a young population in Mashhad, Iran. *Ophthalmic Physiol Opt*. 2014 Sep;34(5):519-27. doi: [10.1111/opo.12147](https://doi.org/10.1111/opo.12147). Epub 2014 Aug 11. PMID: [25131846](https://pubmed.ncbi.nlm.nih.gov/25131846/).
8. Bialasiewicz A, Edward DP. Corneal ectasias: study cohorts and epidemiology. *Middle East Afr J Ophthalmol*. 2013 Jan-Mar;20(1):3-4. doi: [10.4103/0974-9233.106379](https://doi.org/10.4103/0974-9233.106379). PMID: [23580846](https://pubmed.ncbi.nlm.nih.gov/23580846/); PMCID: [PMC3617525](https://pubmed.ncbi.nlm.nih.gov/PMC3617525/).
9. Rana RS, Bajracharya L, Gurung R. Clinical Profile on Keratoconus Presenting at A Tertiary Eye Care Centre- Tilganga Institute of Ophthalmology. *Nepal J Ophthalmol*. 2019 Jul;11(22):138-144. doi: [10.3126/nepjoph.v11i2.27818](https://doi.org/10.3126/nepjoph.v11i2.27818). PMID: [32792689](https://pubmed.ncbi.nlm.nih.gov/32792689/).
10. Zhang XH, Li X. Effect of rigid gas permeable contact lens on keratoconus progression: a review. *Int J Ophthalmol*. 2020 Jul 18;13(7):1124-1131. doi: [10.18240/ijo.2020.07.17](https://doi.org/10.18240/ijo.2020.07.17). PMID: [32685402](https://pubmed.ncbi.nlm.nih.gov/32685402/); PMCID: [PMC7321943](https://pubmed.ncbi.nlm.nih.gov/PMC7321943/).
11. Lim L, Lim EWL. Current perspectives in the management of keratoconus with contact lenses. *Eye (Lond)*. 2020 Dec;34(12):2175-2196. doi: [10.1038/s41433-020-1065-z](https://doi.org/10.1038/s41433-020-1065-z). Epub 2020 Jul 8. PMID: [32641797](https://pubmed.ncbi.nlm.nih.gov/32641797/); PMCID: [PMC7784906](https://pubmed.ncbi.nlm.nih.gov/PMC7784906/).
12. Sarezky D, Orlin SE, Pan W, VanderBeek BL. Trends in Corneal Transplantation in Keratoconus. *Cornea*. 2017 Feb;36(2):131-137. doi: [10.1097/ICO.0000000000001083](https://doi.org/10.1097/ICO.0000000000001083). PMID: [28060057](https://pubmed.ncbi.nlm.nih.gov/28060057/); PMCID: [PMC5315534](https://pubmed.ncbi.nlm.nih.gov/PMC5315534/).
13. Angelo L, Gokul Boptom A, McGhee C, Ziaei M. Corneal Crosslinking: Present and Future. *Asia Pac J Ophthalmol (Phila)*. 2022 Sep 1;11(5):441-452. doi: [10.1097/APO.0000000000000557](https://doi.org/10.1097/APO.0000000000000557). PMID: [36094381](https://pubmed.ncbi.nlm.nih.gov/36094381/).
14. Alhayek A, Lu PR. Corneal collagen crosslinking in keratoconus and other eye disease. *Int J Ophthalmol*. 2015 Apr 18;8(2):407-18. doi: [10.3980/j.issn.2222-3959.2015.02.35](https://doi.org/10.3980/j.issn.2222-3959.2015.02.35). PMID: [25938065](https://pubmed.ncbi.nlm.nih.gov/25938065/); PMCID: [PMC4413599](https://pubmed.ncbi.nlm.nih.gov/PMC4413599/).
15. Li J, Ji P, Lin X. Efficacy of corneal collagen cross-linking for treatment of keratoconus: a meta-analysis of randomized controlled trials. *PLoS One*. 2015 May 18;10(5):e0127079. doi: [10.1371/journal.pone.0127079](https://doi.org/10.1371/journal.pone.0127079). PMID: [25985208](https://pubmed.ncbi.nlm.nih.gov/25985208/); PMCID: [PMC4436191](https://pubmed.ncbi.nlm.nih.gov/PMC4436191/).
16. Knutsson KA, Genovese PN, Paganoni G, Ambrosio O, Ferrari G, Zennato A, Caccia M, Cataldo M, Rama P. Safety and Efficacy of Corneal Cross-Linking in Patients Affected by Keratoconus: Long-Term Results. *Med Sci (Basel)*. 2023 Jun 16;11(2):43. doi: [10.3390/medsci11020043](https://doi.org/10.3390/medsci11020043). PMID: [37367742](https://pubmed.ncbi.nlm.nih.gov/37367742/); PMCID: [PMC10302271](https://pubmed.ncbi.nlm.nih.gov/PMC10302271/).
17. Sitaula S, Singh SK, Gurung A. Bilateral viral keratitis following corneal collagen crosslinking for progressive keratoconus. *J Ophthalmic Inflamm Infect*. 2019 Aug 28;9(1):16. doi: [10.1186/s12348-019-0185-8](https://doi.org/10.1186/s12348-019-0185-8). PMID: [31463554](https://pubmed.ncbi.nlm.nih.gov/31463554/); PMCID: [PMC6713774](https://pubmed.ncbi.nlm.nih.gov/PMC6713774/).
18. Stratton SJ. Population Research: Convenience Sampling Strategies. *Prehosp Disaster Med*. 2021 Aug;36(4):373-374. doi: [10.1017/S1049023X21000649](https://doi.org/10.1017/S1049023X21000649). PMID: [34284835](https://pubmed.ncbi.nlm.nih.gov/34284835/).
19. Wu H, Li L, Luo S, Fang X, Shang X, Xie Z, Xiao X, He H, Lin Z, Liu Z. Safety and efficacy of repeated crosslinking assisted by transepithelial double-cycle iontophoresis in keratoconus progression after primary corneal crosslinking. *Eye (Lond)*. 2021 Nov;35(11):3020-3027. doi: [10.1038/s41433-020-01365-1](https://doi.org/10.1038/s41433-020-01365-1). Epub 2021 Jan 7. PMID: [33414527](https://pubmed.ncbi.nlm.nih.gov/33414527/); PMCID: [PMC8526808](https://pubmed.ncbi.nlm.nih.gov/PMC8526808/).
20. Buzzonetti L, Petrocelli G, Valente P, Iarossi G, Ardia R, Petroni S, Parrilla R. Iontophoretic Transepithelial Collagen Cross-Linking Versus Epithelium-Off Collagen Cross-Linking in Pediatric Patients: 3-Year Follow-Up. *Cornea*. 2019 Jul;38(7):859-863. doi: [10.1097/ICO.0000000000001965](https://doi.org/10.1097/ICO.0000000000001965). PMID: [31026242](https://pubmed.ncbi.nlm.nih.gov/31026242/).
21. Çerman E, Tokar E, Ozarslan Ozcan D. Transepithelial versus epithelium-off crosslinking in adults with progressive keratoconus. *J Cataract Refract Surg*. 2015 Jul;41(7):1416-25. doi: [10.1016/j.jcrs.2014.10.041](https://doi.org/10.1016/j.jcrs.2014.10.041). PMID: [26287880](https://pubmed.ncbi.nlm.nih.gov/26287880/).
22. Kobashi H, Rong SS, Ciolino JB. Transepithelial versus epithelium-off corneal crosslinking for corneal ectasia. *J Cataract Refract Surg*. 2018 Dec;44(12):1507-1516. doi: [10.1016/j.jcrs.2018.08.021](https://doi.org/10.1016/j.jcrs.2018.08.021). Epub 2018 Oct 9. PMID: [30314751](https://pubmed.ncbi.nlm.nih.gov/30314751/); PMCID: [PMC8561077](https://pubmed.ncbi.nlm.nih.gov/PMC8561077/).
23. Naderan M, Shoar S, Kamaledin MA, Rajabi MT, Naderan M, Khodadadi M. Keratoconus Clinical Findings According to Different Classifications. *Cornea*. 2015 Sep;34(9):1005-11. doi: [10.1097/ICO.0000000000000537](https://doi.org/10.1097/ICO.0000000000000537). PMID: [26203749](https://pubmed.ncbi.nlm.nih.gov/26203749/).
24. Seyedian MA, Aliakbari S, Mirafteb M, Hashemi H, Asgari S, Khabazkhoob M. Corneal Collagen Cross-Linking in the Treatment of Progressive Keratoconus: A Randomized Controlled Contralateral Eye Study. *Middle East Afr J Ophthalmol*. 2015 Jul-Sep;22(3):340-5. doi: [10.4103/0974-9233.159755](https://doi.org/10.4103/0974-9233.159755). PMID: [26180474](https://pubmed.ncbi.nlm.nih.gov/26180474/); PMCID: [PMC4502179](https://pubmed.ncbi.nlm.nih.gov/PMC4502179/).

25. Vohra V, Tuteja S, Gurnani B, Chawla H. Collagen Cross Linking for Keratoconus. 2023 Jun 11. In: StatPearls [Internet]. Treasure Island (FL): StatPearls Publishing; 2025 Jan-. PMID: 32965942.
26. Qin D, Han Y, Wang L, Yin H. Recent advances in medicinal compounds related to corneal crosslinking. *Front Pharmacol*. 2023 Sep 29;14:1232591. doi: 10.3389/fphar.2023.1232591. PMID: 37841929; PMCID: PMC10570464.
27. D'Oria F, Bagaglia SA, Alio Del Barrio JL, Alessio G, Alio JL, Mazzotta C. Refractive surgical correction and treatment of keratoconus. *Surv Ophthalmol*. 2024 Jan-Feb;69(1):122-139. doi: 10.1016/j.survophthal.2023.09.005. Epub 2023 Sep 27. PMID: 37774800.
28. Soeters N, van der Valk R, Tahzib NG. Corneal cross-linking for treatment of progressive keratoconus in various age groups. *J Refract Surg*. 2014 Jul;30(7):454-60. doi: 10.3928/1081597X-20140527-03. Epub 2014 Jun 3. PMID: 24892379.
29. Magli A, Forte R, Tortori A, Capasso L, Marsico G, Piozzi E. Epithelium-off corneal collagen cross-linking versus transepithelial cross-linking for pediatric keratoconus. *Cornea*. 2013 May;32(5):597-601. doi: 10.1097/ICO.0b013e31826cf32d. PMID: 23132450.
30. Zarei-Ghanavati S, Khakshour H, Vejdani M, Ghooshkhane H, Vejdani A. Evaluation of Changes in Visual Acuity, Contrast Sensitivity and Aberrations in Patients with Keratoconus after Corneal Collagen Cross-linking. *J Ophthalmic Vis Res*. 2017 Jul-Sep;12(3):260-264. doi: 10.4103/jovr.jovr_30_16. PMID: 28791057; PMCID: PMC5525493.
31. Wollensak G, Spoerl E, Seiler T. Riboflavin/ultraviolet-a-induced collagen crosslinking for the treatment of keratoconus. *Am J Ophthalmol*. 2003 May;135(5):620-7. doi: 10.1016/s0002-9394(02)02220-1. PMID: 12719068.
32. Vinciguerra P, Albè E, Trazza S, Rosetta P, Vinciguerra R, Seiler T, Epstein D. Refractive, topographic, tomographic, and aberrometric analysis of keratoconic eyes undergoing corneal cross-linking. *Ophthalmology*. 2009 Mar;116(3):369-78. doi: 10.1016/j.ophtha.2008.09.048. Epub 2009 Jan 22. PMID: 19167087.
33. Sykakis E, Karim R, Evans JR, Bunce C, Amissah-Arthur KN, Patwary S, McDonnell PJ, Hamada S. Corneal collagen cross-linking for treating keratoconus. *Cochrane Database Syst Rev*. 2015 Mar 24;2015(3):CD010621. doi: 10.1002/14651858.CD010621.pub2. PMID: 25803325; PMCID: PMC10645161.